Esophagus



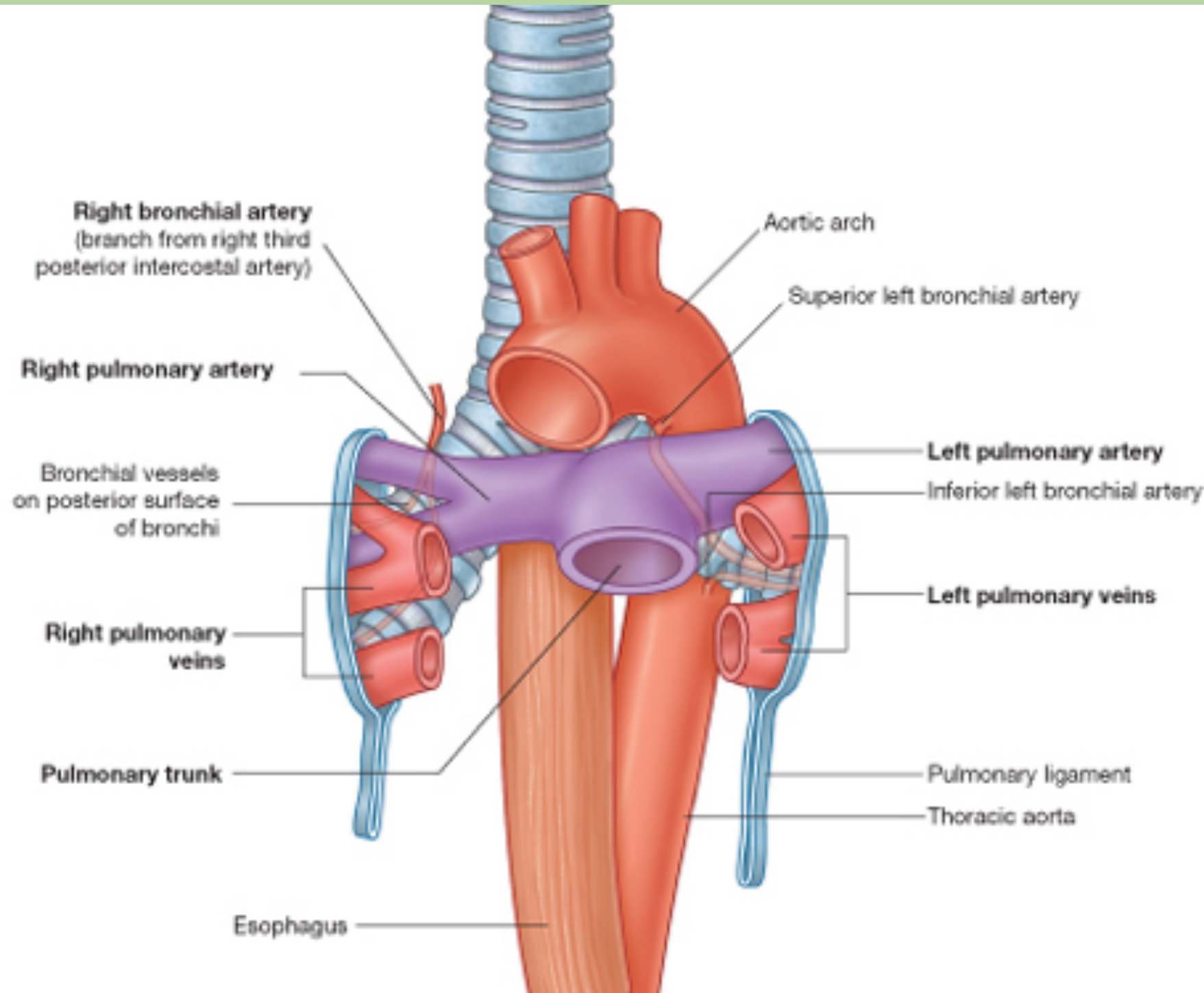

- Approximately 25 cm long muscular tube from C6 to T11
- Location: right behind the trachea
- Esophageal hiatus of the diaphragm (T10, right crus)
- Lined by stratified squamous non-keratinized epithelium
- Upper oesophageal sphincter (at the cricopharyngeus), lower oesophageal sphincter (at the cardia)

Parts:

- **cervical**
- **thoracic**
- **abdominal**